# Deep Muscles of the Back and Posterior Neck

Responsible for neck and head extension, lateral flexion, and rotation

Affect trunk movements

Play a role in maintaining proper spinal curve

Complex column extending from sacrum to skull

In these areas, massage is most effective when applied with a slow, sustained, broad-based compressive force.

Superficial group Ligamentum nuchae of back muscles Trapezius Levator scapulae Rhomboid minor Supraspinatus Infraspinatus Teres minor Rhomboid major Teres major Serratus anterior Latissimus dorsi

Intermediate group of back muscles – serratus posterior muscles

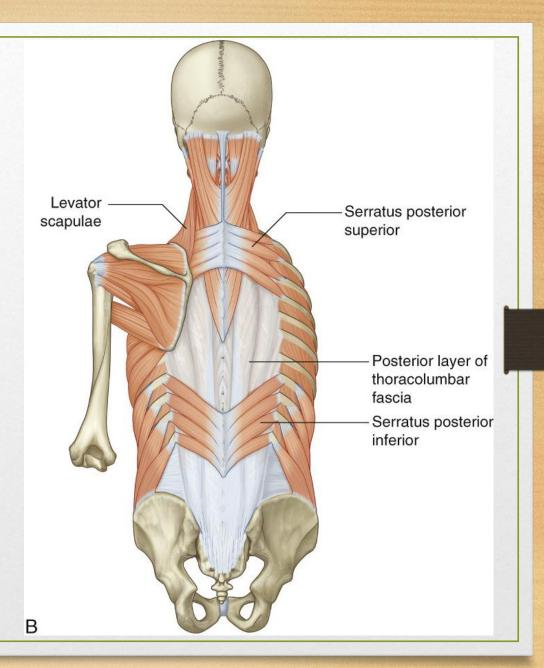

Deep group of back muscles – erector spinae muscles

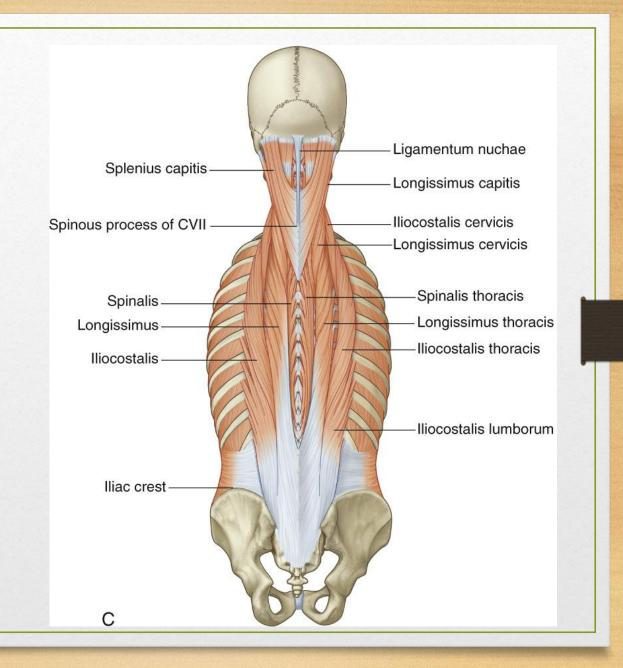

Deep group of back muscles – transversospinales and segmental muscles and suboccipital muscles

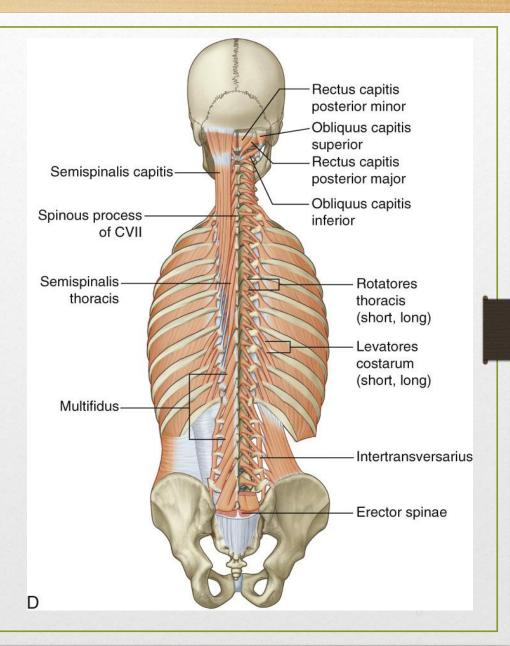

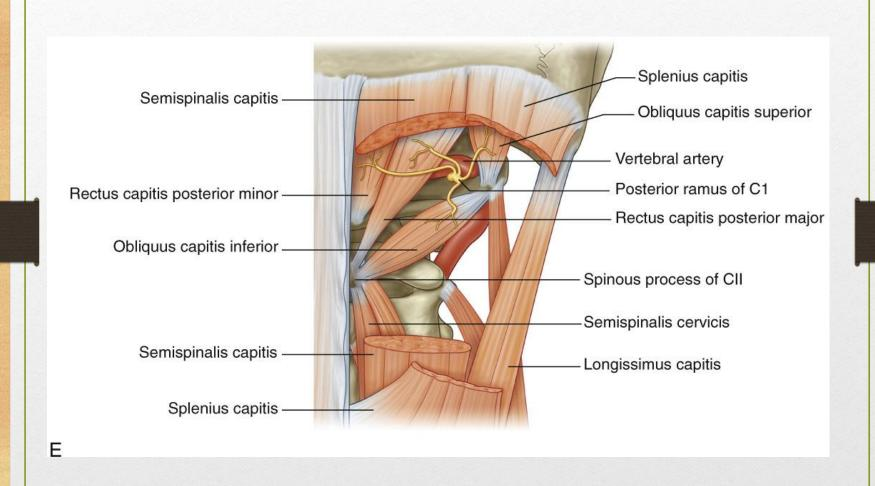

#### Deep Posterior Cervical Muscles

Splenius capitis and splenius cervicis

What is the referred pain pattern of the splenius capitis and splenius cervicis?

To the top of the skull, the eye, and the shoulder.

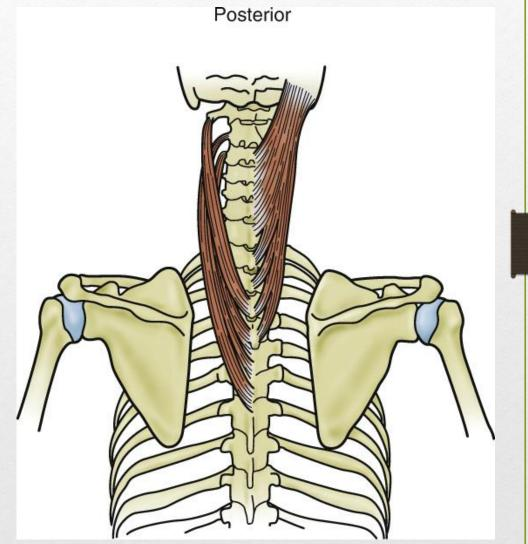

### Vertical Muscles Erector Spinae

Group I

Iliocostalis lumborum, iliocostalis thoracis, and iliocostalis cervicis

What is the isometric function of the iliocostalis lumborum, iliocostalis thoracis, and iliocostalis cervicis?

These muscles stabilize the spine and pelvis.

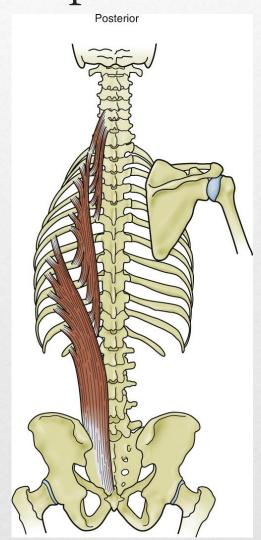

### Vertical Muscles Erector Spinae Group

 $\Pi$ 

Longissimus thoracis, longissimus cervicis, and longissimus capitis

Longissimus means "the longest"; the muscles pictured on the left relate to the thorax, neck, and head, respectively.

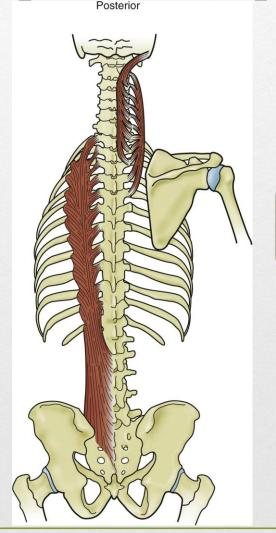

Spinalis thoracis, spinalis cervicis, and spinalis capitis

What are the referred pain patterns of the spinalis thoracis, spinalis cervicis, and spinalis capitis?

The scapular, lumbar, abdominal, and gluteal areas.

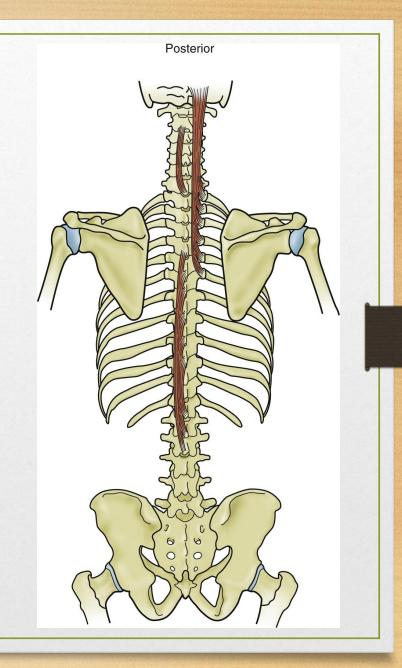

# Oblique Muscles Transversospinales Group I

Semispinalis thoracis, semispinalis cervicis, and semispinalis capitis

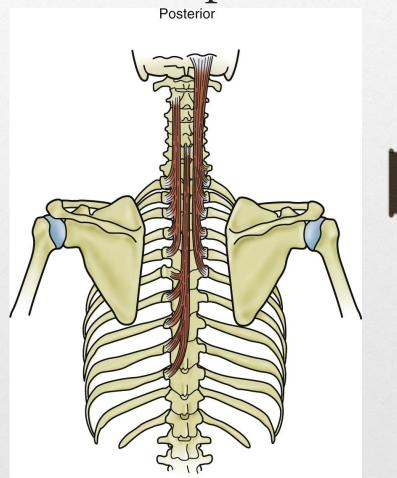

#### Multifidus

What does multifidus mean?

Many split parts.

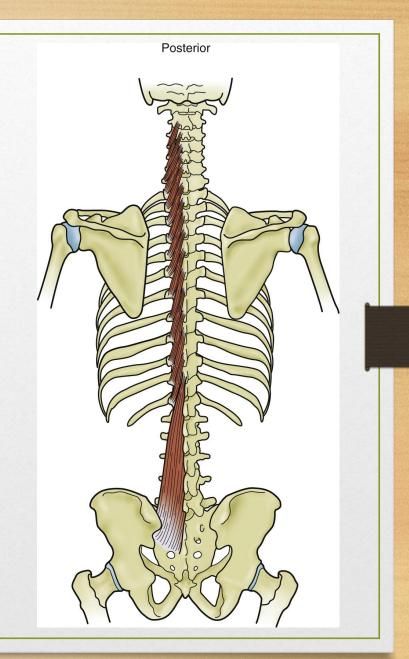

What is the eccentric function of the semispinalis thoracis, semispinalis cervicis, and semispinalis capitis?

These muscles engage in flexion and contralateral lateral flexion of the trunk, neck, and head.

# Oblique Muscles Transversospinales Group II Posterior

Rotatores

The referred pain area of the rotatores is local.

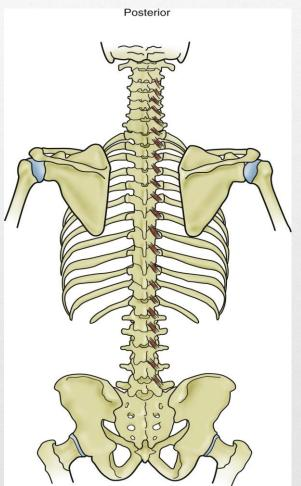

Intertransversarii lumborum, intertransversarii thoracis, and intertransversarii cervicis

These muscles allow lateral flexion of the trunk and neck at the spinal joints.

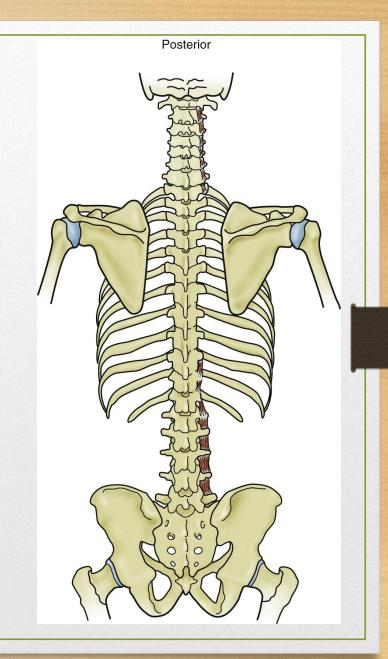

# Oblique Muscles Transversospinales Group III

Interspinalis lumborum, interspinalis thoracis, and interspinalis cervicis

Interspinalis means between or among the parts of the spine.

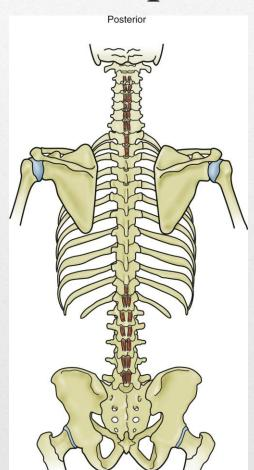

### Suboccipital Muscles I

Rectus capitis posterior major

What is the referred pain pattern of the rectus capitis posterior major?

Around the ear on the sameside, sensation of compressed junction of skull and neck, and bandlike headache.

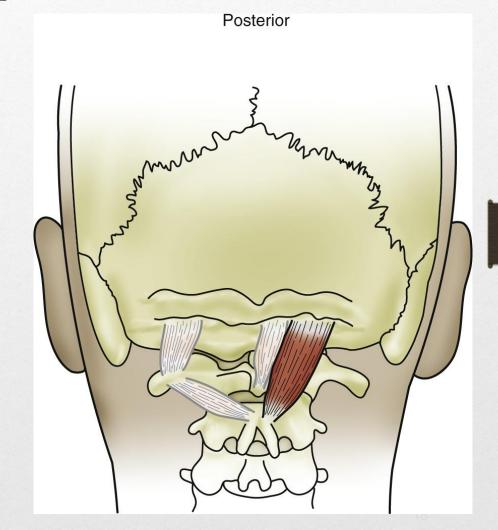

### Suboccipital Muscles II

Rectus capitis posterior minor

What is the eccentric function of the rectus capitis posterior minor?

It restrains flexion of the head.

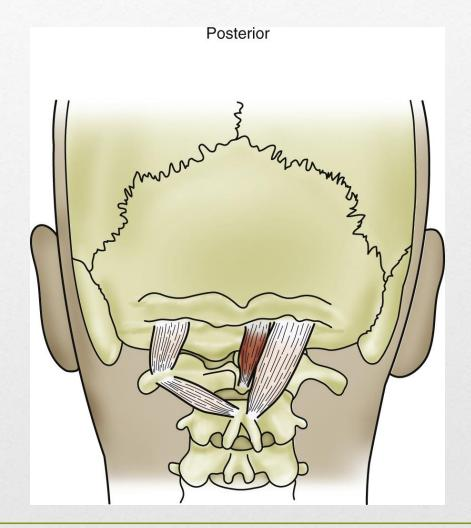

Obliquus capitis superior

What does obliquus mean?

Slanting.

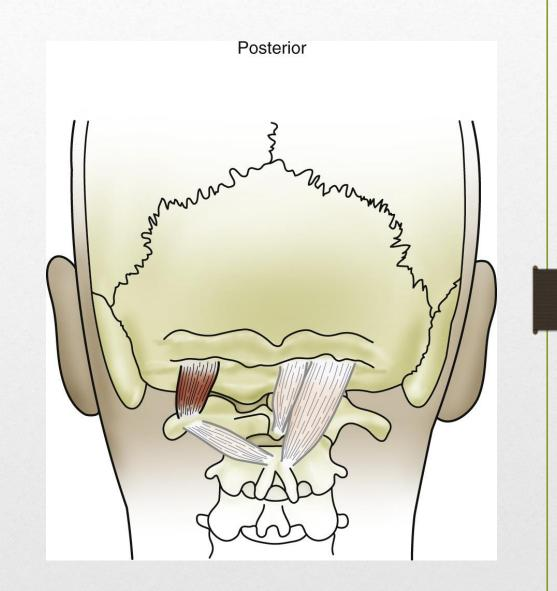

### Suboccipital Muscles III

Obliquus capitis inferior

In its isometric function, the obliquus capitis inferior stabilizes the upper cervical spine.

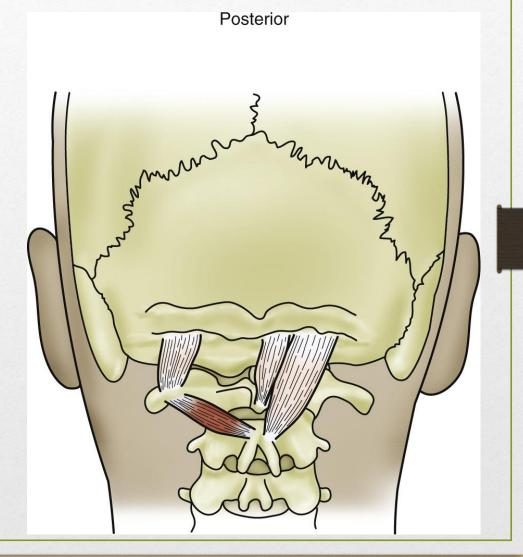

### To Test

Access Code: 98DA

Please write down code. You will be asked for it

Once you have successfully passed the test (70% correct), please email Kim Jackson at kim\_hotschool@yahoo.com. We will email you your CE certificate within 7 business days.